

Atypical Hemolytic Uremic Syndrome Occurring After Receipt of mRNA-1273 COVID-19 Vaccine Booster: A Case Report

Kathleen J. Claes, Inge Geerts, Wim Lemahieu, Alexander Wilmer, Dirk R.J. Kuypers, Priyanka Koshy, and Sara Ombelet

Atypical hemolytic uremic syndrome (aHUS) is a subtype of thrombotic microangiopathy (TMA) characterized by a dysregulation of the alternative complement pathway. Here, we report a previously healthy 38-year-old woman in whom aHUS developed after a COVID-19 vaccine booster. One day after receipt of a booster dose of mRNA-1273 vaccine, she felt ill. Because of persistent headache, nausea, and general malaise, she went to her general practitioner, who referred her to the hospital after detecting hypertension and acute kidney injury. A diagnosis of TMA was made. Her treatment consisted of blood pressure control, hemodialysis, plasma exchange, and respiratory support. Kidney biopsy confirmed the diagnosis of acute TMA. The patient was referred for treatment with eculizumab, and kidney function improved after initiation of this therapy. Genetic analysis revealed a pathogenic C3 variant. SARS-CoV-2 infection as a trigger for complement activation and development of aHUS has been described previously. In addition, there is one reported case of aHUS occurring after receipt of the adenovirus-based COVID-19 vaccine ChAdOx1 nCoV-19, but, to our knowledge, this is the first case of aHUS occurring after a booster dose of an mRNA COVID-19 vaccine in a patient with an underlying pathogenic variant in complement C3. Given the time frame, we hypothesize that the vaccine probably was the trigger for development of aHUS in this patient.

Complete author and article information provided at end of article.

Am J Kidney Dis. XX(X):1-4. Published online month xx, xxxx.

doi: 10.1053/j.ajkd.2022.07.012

© 2022 by the National Kidney Foundation, Inc.

Introduction

Thrombotic microangiopathy (TMA) is a group of diseases defined by the triad of Coombs-negative hemolytic anemia, thrombocytopenia, and organ damage.¹ Atypical hemolytic uremic syndrome (aHUS) is an ultra-rare disease classified among the TMAs and is characterized by acquired or genetic dysregulation of the alternative complement pathway. This leads to endothelial dysfunction and thrombosis of the small vessels, resulting in the associated clinical signs and symptoms. aHUS has a variable penetrance, and the occurrence of the disease is dependent on the presence of a high-risk genetic polymorphism and a triggering event. Several triggers have been described previously, most frequently infection, drugs, and pregnancy.² Severe acute respiratory syndrome coronavirus 2 (SARS-CoV-2) has recently been identified as one of the triggering viral agents that can activate complement in the context of patients with a first episode of aHUS as well as cases of relapse.^{3,4} aHUS occurring after vaccination is rare. Here we present a patient in whom aHUS developed after COVID-19 booster vaccination with mRNA-1273.

Case Report

A 38-year-old woman received a booster dose (half dose) of the mRNA-1273 COVID-19 vaccine (Moderna) in January 2022. One day after the injection, she felt ill with headache and general malaise. On the following days, the headache persisted and she experienced nausea and loose stools for 2 days. On the sixth day after vaccination, she went to a

general practitioner because of persistent headache and general malaise. She had no fever or respiratory symptoms.

Her primary vaccine series consisted of 2 doses of the mRNA COVID-19 vaccine BNT162b2 (Pfizer BioNTech) and was completed 5 months before the booster vaccination. After the first and second doses of the primary series, she had only minimal symptoms, with swelling and pain at the injection site. A routine blood test was done the day before the booster vaccination, at which time she had a creatinine concentration of 0.86 mg/dL (reference range, 0.5-0.9 mg/dL) and platelet count of $277 \times 10^3/\mu\text{L}$ (reference range, $167-399 \times 10^3/\mu\text{L}$). She had been taking the same oral contraceptive agent (ethinylestradiol/dienogest; marketed as LOUISE [Mithra Pharmaceuticals]) for approximately 3 years. The examination by the general practitioner found severe new-onset arterial hypertension, and treatment with nebivolol was started. Laboratory testing showed acute kidney injury (AKI; creatinine level, 3.9 mg/dL), thrombocytopenia (platelet count, $57 \times 10^3/\mu\text{L}$), and anemia (hemoglobin level, 9.1 g/L). She was referred to the hospital.

Laboratory findings on admission 2 days after the testing performed by the general practitioner showed worsening AKI (creatinine level, 6.4 mg/dL), thrombocytopenia, and Coombs-negative hemolytic anemia with a low C-reactive protein value. Microscopic examination of the peripheral blood smear showed an excess of schistocytes (approximately 30 schistocytes per 1,000 red blood cells), confirming the diagnosis of TMA; samples were collected to assay ADAMTS-13 protease (von Willebrand factor protease) activity and complement factors, and plasma exchange and dialysis treatment were started after

Table 1. Complement Diagnostics

Test	Value	Reference Range
CH ₅₀ , U/mL	83	41-94
Complement C3, mg/dL	82	72-156
Complement C3d, mg/dL	1.3	<1.2
Complement C4, mg/dL	25	10-46
Factor B, mg/dL	9	11-22
Factor Bb, mg/dL	0.5	<0.15
sC5b-9 complex, mg/dL	1051	<314
Factor H antibodies, AU	<53	<150
Factor H, mg/dL	63	37-73
Factor H activity	91%	79%-108%
Factor I, mg/dL	17.3	7-10.7

Abbreviations: AU, arbitrary units; CH₅₀, 50% hemolytic complement activity.

collection of the samples. Further treatment consisted of hypertension management with a need for intravenous antihypertensive medication. After administration of plasma during the plasma exchange, the patient experienced dyspnea, and a chest radiograph showed an infiltrate with a differential diagnosis of pulmonary edema and infection. Intravenous antibiotic agents were added. The required vaccines in preparation for treatment with eculizumab were administered. Following plasma exchange and antihypertensive treatment, the hematological parameters rapidly responded, but the patient continued to require dialysis. In total, she received 7 sessions of plasma-exchange therapy.

Further evaluation to detect a possible underlying disease was performed. There were negative results for viral screening, pneumococcal antigen detection, and immunological screening (for antinuclear factor, antineutrophil cytoplasmic antibodies, and anti-glomerular basement membrane antibodies). Because the patient had a history of frequent travel, testing for malaria was also performed, yielding negative results. Shiga toxin-producing *Escherichia coli* (STEC) hemolytic uremic syndrome was ruled out by polymerase chain reaction and antigen testing. No serological testing was performed, but the patient did not have diarrhea. Polymerase chain reaction testing for SARS-CoV-2 remained negative. Table 1 provides results of complement diagnostic tests. CH₅₀ and C3 were within reference ranges, but there were increases in sC5b-9 complex, C3d, and factor Bb. There were no signs of chronic or malignant hypertension on eye examination and echocardiography.

A kidney biopsy performed on day 1 confirmed acute TMA involving glomeruli and arterioles, with ischemic wrinkling of the capillary tuft, mesangiolytic, endothelial cell swelling, and fibrin thrombi (Fig 1). Chronicity grading according to the method proposed by Sethi et al⁵ rendered a score of 0 of 10. After ADAMTS-13 activity was found to be within the reference range (87%), eculizumab was initiated, after which diuresis steadily improved and dialysis could be stopped 2 weeks later. Kidney function further recovered. At the time of writing, after 3 months of eculizumab, serum creatinine level has decreased to 1.04 mg/dL (corresponding

to an estimated glomerular filtration rate of 68 mL/min/1.73 m²). Genetic analysis revealed a pathogenic (class V) variant in the C3 gene, a substitution of thymine for cytosine at nucleotide 481 of the coding sequence (c.481C>T). Risk haplotype evaluation showed that the patient was homozygous for the membrane cofactor protein risk haplotype MCP_{GGAAC}. No other pathogenic variants were found.

Discussion

Here we describe what is, to our knowledge, the first case of aHUS developing after a booster dose of the mRNA-1273 COVID-19 vaccine in a patient with an underlying variant in the complement C3 gene who was also homozygous for the MCP risk haplotype.

aHUS is caused by a genetic or acquired dysregulation of the alternative pathway. In approximately 60%-70% of patients, an underlying variant can be found.^{1,2} The penetrance and disease severity for the pathogenic variant in complement C3 that was found in our patient is known to be modulated by inheritance of documented risk haplotypes.⁶ In addition to having this class V variant in C3, our patient was homozygous for the MCP_{GGAAC} risk haplotype, further increasing the risk of disease.⁷

However, given the variable disease penetrance, an additional trigger can usually be found at the time of acute clinical disease. The most common triggers described in the literature as being associated with aHUS are infections, immunization, transplant, pregnancy, drugs, and metabolic conditions. aHUS following vaccination, mainly for hepatitis B virus, has been reported in the literature, albeit rarely.⁸

COVID-19 has recently been identified as a trigger for acute illness or relapse of aHUS.^{3,4} Since the start of the pandemic, several cases of TMA after COVID-19 have been published, and in vivo and in vitro data provide evidence of activation of the complement system following SARS-CoV-2 infection. In particular, increased plasma levels of complement markers were found in patients with COVID-19, correlating with disease severity.⁹⁻¹³ In vitro data further corroborate these findings by demonstrating that SARS-CoV-2 spike proteins activate complement.¹⁴ Thus, one might speculate that, because mRNA-based COVID-19 vaccines use the spike protein as an immunogenic target, vaccination might act as a trigger for complement activation. Indeed, Gerber et al reported a group of patients with paroxysmal nocturnal hemoglobinuria who had severe hemolysis after mRNA-based COVID-19 vaccination.¹⁵ Based on the absence of a direct effect of the SARS-CoV-2 spike protein on hemolysis by cell lysis testing, these authors postulated that strong complement amplification is responsible for the clinically observed hemolysis.¹⁵

It is noteworthy that our patient did not experience major side effects or health issues after the first 2 doses of BNT162b2. However, a recent report suggests that recipients of mRNA-1273 experienced more severe side effects but had a greater antibody response to COVID-19 vaccination.¹⁶ This is further corroborated by safety monitoring in the United

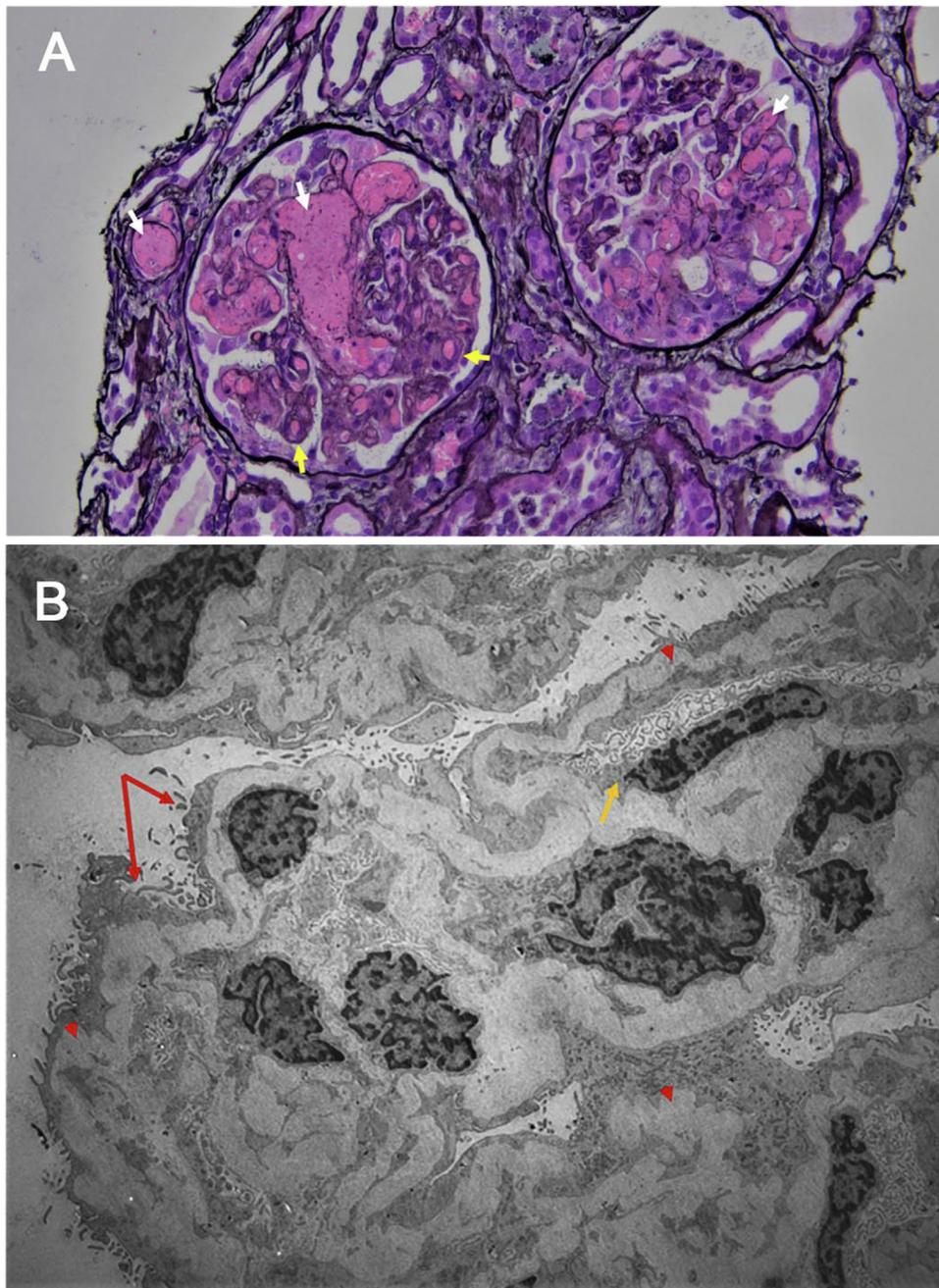

Figure 1. Thrombotic microangiopathy findings in kidney biopsy specimens. (A) Light microscopy shows fibrin thrombi present in glomeruli and arterioles (white arrows), “tram-track” appearance of glomerular capillary wall (yellow arrows), and presence of severe acute tubular injury (silver stain; original magnification, $\times 200$). (B) Ultrastructural examination by electron microscopy shows severe foot-process effacement (red arrow), ischemic wrinkling of glomerular capillary wall (red arrowhead), and endothelial cell swelling with loss of endothelial fenestrations (yellow arrow; original magnification, $\times 1,100$).

States that revealed that, in these surveillance data, among those who received BNT162b2 or Ad26.COVS (Janssen [Johnson & Johnson]) vaccine for the primary series, the odds of reporting a systemic reaction were greater among recipients of a heterologous mRNA-1273 vaccine booster than among recipients of a homologous booster.¹⁷ As part of a study of complement dysregulation in COVID-19, Yu et al analyzed complement activation in 5 healthy volunteers following BNT162b2 vaccination, and found that the 2

volunteers experiencing systemic side effects had an increase in serum Bb, a marker of complement activation.¹² Therefore, it could be theorized that patients with known risk factors for aHUS should avoid heterologous vaccination, particularly with mRNA-1273.

TMA following COVID-19 vaccination is rarely described. Recently, a case of TMA following the first dose of ChAdOx1 nCoV-19 (Oxford-AstraZeneca), an adenovirus-based COVID-19 vaccine, in a patient with an underlying genetic variant was

reported, and a fatal case of rhabdomyolysis with TMA and positive for the lupus anticoagulant was reported after mRNA-1273 administration.^{18,19} These case reports underline the importance of reporting serious adverse events to provide more insight into a possible association or a higher risk in patients with an underlying complement abnormality.

In conclusion, we present a case of aHUS occurring 1 week after a booster dose of the mRNA-1273 COVID-19 vaccine. Although we cannot prove a causal relationship between vaccination and the subsequent occurrence of aHUS, we hypothesize that the vaccine was the trigger for disease development in this patient with an underlying complement variant. The hypothesis is further supported by the observation that the patient's platelet count was within the reference range 1 day before vaccination. However, safety vigilance will continue and will provide further data on the occurrence of de novo or relapse of aHUS after mRNA COVID-19 vaccination.

Article Information

Authors' Full Names and Academic Degrees: Kathleen J. Claes, MD, PhD, Inge Geerts, PharmD, Wim Lemahieu, MD, PhD, Alexander Wilmer, MD, PhD, Dirk R.J. Kuypers, MD, PhD, Priyanka Koshy, MD, and Sara Ombelet, MD.

Authors' Affiliations: Department of Microbiology, Immunology and Transplantation, Nephrology and Renal Transplantation Research Group (KJC, DRJK) and Department of Microbiology, Immunology and Transplantation, Laboratory for Clinical Infectious and Inflammatory Disorders (AW), KU Leuven; Department of Nephrology and Renal Transplantation (KJC, DRJK), Department of General Internal Medicine, Medical Intensive Care Unit (AW), and Department of Pathology (PK), UZ Leuven, Leuven; and Departments of Laboratory Medicine (IG) and Department of Nephrology (WL, SO), Imelda Hospital, Bonheiden, Belgium.

Address for Correspondence: Kathleen J. Claes, MD, PhD, Department of Nephrology and Renal Transplantation, UZ Leuven, Herestraat 49, B-3000 Leuven, Belgium. Email: kathleen.claes@uzleuven.be

Support: None.

Financial Disclosure: Dr Claes is a member of the advisory board of Alexion. The other authors declare that they have no relevant financial interests.

Patient Protections: The authors declare that, using a form approved by the ethics committee of UZ Leuven, they have obtained consent from the patient reported in this article for publication of the information about her that appears within this Case Report.

Peer Review: Received March 4, 2022. Evaluated by 2 external peer reviewers, with direct editorial input from the Pathology Editor, an Associate Editor, and a Deputy Editor. Accepted in revised form July 22, 2022.

References

- Loirat C, Fakhouri F, Ariceta G, et al; HUS International. An international consensus approach to the management of atypical hemolytic uremic syndrome in children. *Pediatr Nephrol*. 2016;31(1):15-39. doi:10.1007/s00467-015-3076-8
- Kavanagh D, Goodship TH, Richards A. Atypical hemolytic uremic syndrome. *Semin Nephrol*. 2013;33(6):508-530. doi:10.1016/j.semnephrol.2013.08.003
- Kaufeld J, Reinhardt M, Schröder C, et al. Atypical hemolytic and uremic syndrome triggered by infection with SARS-CoV-2. *Kidney Int Rep*. 2021;10:2709-2712. doi:10.1016/j.ekir.2021.07.004
- Ville S, Le Bot S, Chapelet-Debout A, et al. Atypical HUS relapse triggered by COVID-19. *Kidney Int*. 2021;99(1):267-268. doi:10.1016/j.kint.2020.10.030
- Sethi S, D'Agati VD, Nast CC, et al. A proposal for standardized grading of chronic changes in native kidney biopsy specimens. *Kidney Int*. 2017;91(4):787-789. doi:10.1016/j.kint.2017.01.002
- Roumenina LT, Frima FT, Miller EC, et al. A prevalent C3 mutation in aHUS patients causes a direct C3 convertase gain of function. *Blood*. 2012;119(18):4182-4191. doi:10.1182/blood-2011-10-383281
- Martinez-Barricarte R, Heurich H, López-Perrote A, et al. The molecular and structural bases for the association of complement C3 mutations with atypical hemolytic uremic syndrome. *Mol Immunol*. 2015;66(2):263-273. doi:10.1016/j.molimm.2015.03.248
- Geerdink LM, Westra D, van Wijk JA, et al. Atypical hemolytic uremic syndrome in children: complement mutations and clinical characteristics. *Pediatr Nephrol*. 2012;27(8):1283-1291. doi:10.1007/s00467-012-2131-y
- Cugno M, Meroni PL, Gualtierotti R, et al. Complement activation in patients with COVID-19: A novel therapeutic target. *J Allergy Clin Immunol*. 2020;146(1):215-217. doi:10.1016/j.jaci.2020.05.006
- Henry BM, Szergiyuk I, de Oliveira MHS, et al. Complement levels at admission as a reflection of coronavirus disease 2019 (COVID-19) severity state. *J Med Virol*. 2021;93(9):5515-5522. doi:10.1002/jmv.27077
- de Nooijer AH, Grondman I, Janssen NAF, et al. RCI-COVID-19 study group. Complement activation in the disease course of coronavirus disease 2019 and its effects on clinical outcomes. *J Infect Dis*. 2021;223(2):214-224. doi:10.1093/infdis/jiaa646
- Yu J, Gerber GF, Chen H, et al. Complement dysregulation is associated with severe COVID-19 illness. *Haematologica*. 2021. doi:10.3324/haematol.2021.279155
- Afzali B, Noris M, Lambrecht BN, Kemper C. The state of complement in COVID-19. *Nat Rev Immunol*. 2022;22(2):77-84. doi:10.1038/s41577-021-00665-1
- Yu J, Yuan X, Chen H, Chaturvedi S, Braunstein EM, Brodsky RA. Direct activation of the alternative complement pathway by SARS-CoV-2 spike proteins is blocked by factor D inhibition. *Blood*. 2020;136(18):2080-2089. doi:10.1182/blood.202008248
- Gerber GF, Yuan X, Yu J, et al. COVID-19 vaccines induce severe hemolysis in paroxysmal nocturnal hemoglobinuria. *Blood*. 2021;137(26):3670-3673. doi:10.1182/blood.2021011548
- Kelliher MT, Levy JJ, Nerenz RD, et al. Comparison of symptoms and antibody response following administration of Moderna or Pfizer SARS-CoV-2 vaccines. *Arch Pathol Lab Med*. 2022;146(6):677-685. doi:10.5858/arpa.2021-0607-SA
- Hause AM, Baggs J, Marquez P, et al. Safety monitoring of COVID-19 vaccine booster doses among adults — United States, September 22, 2021–February 6, 2022. *MMWR Morb Mortal Wkly Rep*. 2022;71:249-254. doi:10.15585/mmwr.mm7107e1
- Ferrer F, Roldão M, Figueiredo C, Lopes K. Atypical hemolytic uremic syndrome after ChAdOx1 nCoV-19 vaccination in a patient with homozygous CFHR3/CFHR1 gene deletion. *Nephron*. 2021;146(2):185-189. doi:10.1159/000519461
- Kamura Y, Terao T, Akao S, Kono Y, Honma K, Matsue K. Fatal thrombotic microangiopathy with rhabdomyolysis as an initial symptom after the first dose of mRNA-1273 vaccine: a case report. *Int J Infect Dis*. 2022;117:322-325. doi:10.1016/j.ijid.2022.02.031